

Two novel TSC2 mutations in Chinese patients with tuberous sclerosis complex

Sir,

Tuberous sclerosis complex (TSC, OMIM 191100) is a rare autosomal dominant disorder characterized by widespread hamartomas in several organs, including the skin, brain, kidney and eye. The cutaneous manifestations in TSC, including hypomelanotic macules, facial angiofibromas, forehead fibrous plaques, shagreen patches, unguis fibroma, and molluscum fibrosum pendulum [Figure 1], are common and typically the first clue to the diagnosis.^[1]

Mutations in either the TSC1 gene on chromosome 9q34 or the TSC2 gene on chromosome 16p13.3 cause TSC. The TSC1 and TSC2 gene products, hamartin and tuberin respectively, interact to form a protein

complex. The hamartin-tuberin complex inhibits the mammalian target of rapamycin (mTOR) signaling pathway, which controls cell growth and proliferation.^[2] Until now, more than 500 TSC1 and nearly 1300 TSC2 unique allelic variants have been reported (http://chromium.liacs.nl/lovd/index.php?select_db=TSC1 or [db=TSC2](http://chromium.liacs.nl/lovd/index.php?select_db=TSC2)), but there are no particular regions within the TSC1 or TSC2 gene in which mutations occur at a high rate.

Here, we performed a genetic investigation in six sporadic Chinese TSC cases. For each case, the diagnosis was confirmed by revised diagnostic criteria for TSC and histopathological findings. After informed consent and approval of human medical and ethics committee of Shandong Provincial Institute of Dermatology and Venereology, genomic DNA was extracted from the peripheral blood of the six cases and one hundred normal healthy Chinese people. All encoding exons of TSC1 and TSC2 gene, including intron-exon boundaries, were amplified by polymerase chain reaction using the previous primers.^[3] After amplification, products were purified and directly sequenced on ABI 3130XL Genetic analyzer. Two novel mutations of TSC2 were identified by comparing with the reported cDNA reference sequence (GenBank accession number: X 75621.1) and not found in one hundred controls [Table 1].

The novel missense mutation (c.1583 T > C, p.L528P) of TSC2 has led to the change from leucine to proline, which is particularly significant for proline providing a unique conformational property which was not found in any other residues [Figure 2B].^[4] The other novel single nucleotide substitution (c.975 + 1 G > T) occurred at the conserved 5' splicing donor site of intron 9 [Figure 2a], which could result in the generation of abnormal mRNA including exon skipping, a combination of exon skipping and use of cryptic splice



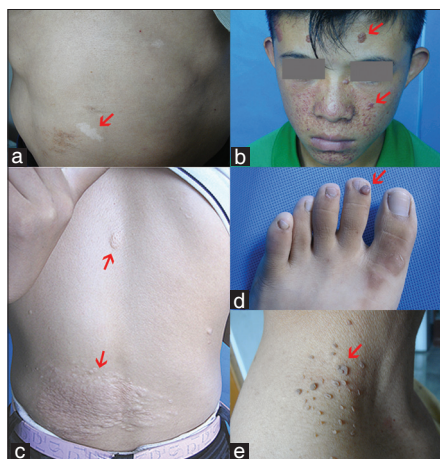

Figure 1: Cutaneous features in TSC. (a) Hypomelanotic macule. (b) Facial angiofibroma. (c) Shagreen patch. (d) Ungual fibroma. (e) molluscum fibrosum pendulum

Table 1: Summary of clinical information and mutations of the patients

NO	Age	Sex	Skin lesion				Neurological findings		Others	Mutation loci		Nucleotide change	Codon change	Mutation type	Reported (times)*
			AF	UF	HM	SP	Seizures	MR		Gene	Location				
3(S)	6 yr	M	+	–	+	+	+	+	Renal cysts	TSC2	Exon26	3094C > T	R1032X	NM	R (8)
4(S)	15 yr	F	+	+	+	+	+	+	Brain tumor	TSC2	ISV9	975+1G > T	–	SP	N
5(S)	20 yr	M	+	+	+	–	–	+	Brain tumor	TSC2	Exon16	1831C > T	R611W	MM	R (17)
6(S)	18 yr	M	+	–	+	–	+	–		TSC2	Exon16	1583T > C	L528P	MM	N
7(S)	5 yr	F	+	–	–	–	+	–		TSC1	Exon8	965T > C	M322T	SNP	R (24)
9(S)	8 yr	F	+	–	+	–	–	–		TSC1	Exon15	1726T > C	L576L	SNP	R (9)

Nucleotide numbering using A of initiator ATG as +1. "+": positive screening; "–": negative screening. S: Sporadic case, AF: Angiofibroma, UF: Ungual fibroma, HM: Hypopigmented macule, MR: Mental retardation, NM: Nonsense mutation, MM: Missense mutation, SP: Splice mutation, SNP: Single nucleotide polymorphism, R: Reported, N: novel, *: the frequency of variants reported from the TSC database (<http://chromium.liacs.nl/lovd>)

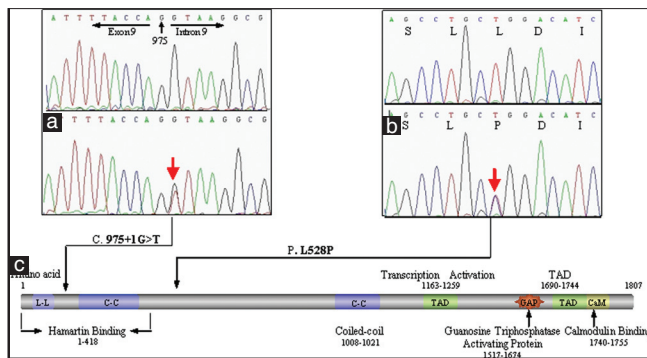

Figure 2: Two novel mutations. (a) c.975 + 1 G > T in intron 9. (b) c.1583 T > C in exon 16. (c) The structure of tuberlin

sites or the inclusion of intronic sequences in the mature mRNA.^[5] The most likely type is the inclusion of intronic sequences in the mature mRNA which would introduce a premature stop codon (TAG) at nucleotide position c.975 + 109_111, resulting in the premature truncation of the tuberlin protein which lacks two coiled-coil domains (C-C) for protein-protein interactions with hamartin, two transcription-activating domains (TAD), GAP homology, and calmodulin (CaM)-binding domains [Figure 2c]. As these domains are functionally important and the patient exhibited no mutation except c.975 + 1 G > T, the splice site mutation was regarded as a causative mutation.

Moreover, we also found two recurrent mutations (p.R611W; p.L576L) in TSC2, which were firstly detected in the Chinese Han patients, and two SNPs (p.M322T; p.L576L) in TSC1 [Table 1]. We failed to find any relationship between the phenotype and genotype.

In summary, we have identified two novel mutations of TSC2 gene involved in Chinese TSC patients, which were predicted to be pathogenic mutations, and four recurrent variants. The cases reported supplement the available clinical and genetic data for TSC worldwide and this study can be useful for genetic counseling and prenatal diagnosis for affected families.

ACKNOWLEDGEMENTS

This work was funded by grants from the 973 Program (2011CB512105) and Project of Medical leading scholar of Shandong Province (2010). We are most grateful to all the individuals who have so willingly participated and encouraged us with these studies.

**Jiabao You^{1,3}, Hong Liu^{1,3}, Xi'an Fu^{1,3},
Mingfei Chen^{1,3}, Guiye Niu^{1,3}, Hongqing Tian^{2,4},
Furen Zhang^{1,2,3,4}**

¹Shandong Provincial Institute of Dermatology and Venereology, Provincial Academy of Medical Science,
²Shandong Provincial Hospital for Skin Diseases, Provincial Academy of Medical Science, ³Shandong Provincial Key Lab for Dermatovenereology, ⁴Shandong Provincial Medical Center for Dermatovenereology, Jinan, Shandong, China

Address for correspondence: Prof. Furen Zhang, Shandong Provincial Institute of Dermatology and Venereology, Jingshi Road, Jinan, Shandong Province, China. E-mail: zhangfuren@hotmail.com

REFERENCES

- Rosser T, Panigrahy A, McClintock W. The diverse clinical manifestations of tuberous sclerosis complex: A review. *Semin Pediatr Neurol* 2006;13:27-36.
- Krymskaya VP. Tumour suppressors hamartin and tuberlin: Intracellular signalling. *Cell Signal* 2003;15:729-39.
- Choi JE, Chae JH, Hwang YS, Kim KJ. Mutational analysis of TSC1 and TSC2 in Korean patients with tuberous sclerosis complex. *Brain Dev* 2006;28:440-6.
- Reiersen H, Rees AR. The hunchback and its neighbours: Proline as an environmental modulator. *Trends Biochem Sci* 2001;26:679-84.
- Krawczak M, Reiss J, Cooper DN. The mutational spectrum of single base-pair substitutions in mRNA splice junctions of human genes: Causes and consequences. *Hum Genet* 1992;90:41-54.

Access this article online	
Quick Response Code:	Website: www.ijdv.com
	DOI: 10.4103/0378-6323.104680