Case Report

DOI: http://dx.doi.org/10.18203/2349-3291.ijcp20203660

Neurofibromatosis type-1 with seizures and cerebrovascular malformation: a case study

Nishant Gopaal*, Jagdish N. Sharma, Priyanshu Mathur, Vijay Agarwal, Laxman Jadoun

Department of Pediatrics, SMS Medical College, Jaipur, India

Received: 16 July 2020 Accepted: 13 August 2020

*Correspondence:

Dr. Nishant Gopaal, E-mail: nishant.gopal@gmail.com

Copyright: © the author(s), publisher and licensee Medip Academy. This is an open-access article distributed under the terms of the Creative Commons Attribution Non-Commercial License, which permits unrestricted non-commercial use, distribution, and reproduction in any medium, provided the original work is properly cited.

ABSTRACT

Neurofibromatosis type 1 (NF1) is the most common autosomal dominant neurocutaneous among humans. Epilepsy is more prevalent in NF1 patients than in the general population. NF1 vasculopathy is also a significant but underrecognized complication of the disease, affecting both arterial and venous blood vessels. Herein, we report a 2 year old female child with seizures and multiple cafe-au-lait spots on the body. The patient was diagnosed with NF1 based on clinical findings and family history. MRI Brain revealed middle cerebral artery dysplasia. Here we discuss diagnostic and treatment challenges and briefly reviews the existing literature.

Keywords: Case report, Neurocutaneous syndromes, Neurofibromatosis type 1, Epilepsy, seizures, Vascular dysplasia, Vasculopathy, Café-au-lait spots

INTRODUCTION

Neurofibromatosis type 1(NF1), is a common autosomal dominant neurocutaneous disorder, affecting 1 in 3000 individuals worldwide, of which one-half of the cases are familial.¹ This genetic disorder caused by mutations of the NF1 gene which is located on chromosome 17 (17q11.2), while de novo mutations occur primarily in paternally derived chromosome.² Patients with NF1 may present with a variety of central nervous system complaints, such asseizures, learning disability and attention-deficit disorder. Intracranial lesions associated with NF1 include optic gliomas, sphenoid wing dysplasia "unidentified bright objects". In addition, and cerebrovascular diseases, such as Moyamoya syndrome, have been reported but found to be rare.³ Previous reports have estimated that seizures occur in approximately 4-7% of individuals with NF1.⁴ This is considerably higher than the 1-2% incidence reported for the general population.

CASE REPORT

A two year old female child born out of nonconsanguineous marriage was brought to the ER with generalized tonic-clonic type seizures, lasting for 30 minutes. Seizures were aborted by injection. Midazolam and patient was stabilized. Patient had no history of previous seizures, trauma, and fever or toxin ingestion. Family history was highly suggestive of NF1. Patient's maternal great-grandfather, grandmother and mother had history of multiple neurofibromas and cafe-au-lait spots (Figure 1). The patient met all developmental milestones appropriately.

On examination patient was found to have 8 cafe-au-lait spots on the trunk, back, and extremities, measuring more than 5 mm, with the largest one on the back measuring 14 \times 18 cm (Figure 2). No neurofibromas or axillary freckling was observed. Slit lamp examination revealed tiny hypopigmented lesions on the iris (evolving lisch nodules). No neurological or cognitive deficit was

observed. Patient had short stature with her height lying between 2SD to 1SD. Head circumference was between third 50th percentile. Cardiovascular, respiratory and per abdominal examinations were also done and no significant abnormality was detected.

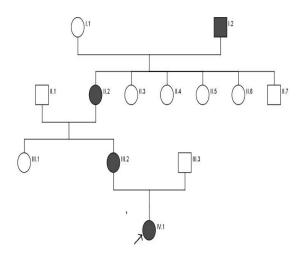

Figure 1: Pedigree chart.

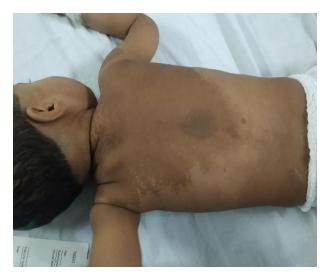

Figure 2: Cafe-au-lait spot.

Patient was started on intravenous valproate on account of high probability of seizure recurrence. Complete blood cell count, blood biochemistry, radiographs of long bones, echocardiography, abdominal and KUB ultrasound were normal. Electroencephalogram was found to be normal.

A 3T contrast MRI of the brain demonstrated flow void in M1 segment of right MCA and replaced by collateral vessels in the expected area of flow of the right MCA (Figure 3, Figure 4), highly suggestive of vascular dysplasia. Brain parenchyma appeared to be normal with preserved grey-white matter differentiation and no focal lesions.Seizures were well controlled on a single antiepileptic and no recurrence was observed during the course of hospitalization and subsequent follow up.

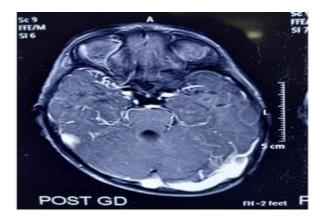

Figure 3: MRI of brain demonstrating flow void.

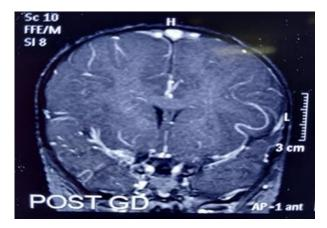

Figure 3: MRI of brain with replaced collateral vessels.

DISCUSSION

NF-1 is multisystemic disease, which affect the skin, central nervous system and bone system. Its diagnosis is based on the clinical criteria established by the National Institutes of Health (NIH) consensus development conference.⁵ According to these criteria, at least two of the following clinical features must be present to make the diagnosis of NF1: six or more café-au-lait macules >5 mm in diameter in prepubertal and >15 mm in diameter in post-pubertal individuals, two or more neurofibromas of any type or one plexiform neurofibroma, freckling in the axillary or inguinal regions, optic glioma, two or more lisch nodules(iris hamartomas), a distinctive bony lesion, such as sphenoid dysplasia or thickening of the long bone cortex with or without pseudoarthrosis and a first-degree relative (parent, sibling, offspring) with NF1 based upon the above criteria.

These criteria are not sensitive to very young children, since many of them may appear gradually over the years, while children over ten years old who do not meet the NIH criteria are less likely to suffer from NF1.⁶ Young children who have only one clinical manifestation without any family history of NF1 should continue to be monitored for appearance of other manifestations since a

definitive diagnosis usually can be made by the time the child is four years of age.

Our patient satisfied the diagnostic criteria with significant cafe-au-lait spots and a positive family history. Unlike other neurocutaneous disorders such as tuberous sclerosis, epilepsy is not a common clinical feature in Neurofibromatosis, occurring in 3.8-7% of NF1 patients,⁷ which is considerably higher than the 1-2% value reported for the general population.

The higher frequency of seizures in this population establishes NF1 as a risk factor for epilepsy. Seizures can be of any type and begin at any age and usually are not attributable to a mass lesion in the brain.⁸ In some studies a higher incidence of focal seizures has been observed.⁹ Focal seizures may be due to an intracranial neoplasm. This subgroup of patients may be heterogeneous in their clinical manifestations, but tend to have medically refractory focal seizures. Thus, new seizures should prompt repeat neuroimaging, even if previous imaging was normal.

Most abnormal EEG recordings revealed focal abnormalities.9 T2-hyperintensities Cerebral in subcortical white matter or mesial temporal lobes may be associated with an increased risk for seizures, especially those in the mesial temporal lobes. Furthermore, temporal lobe T2-hyperintensities similar in appearance on MRI to those classified as "unidentified bright objects" have been identified histologically as DNET or gliosis. A previous report examining the frequency of T2-hyperintensities in individuals with seizures and NF1 found no association between the two.⁴ Within the structural seizures group of patients brain tumours, Moyamoya Syndrome, hydrocephalus, cortico-subcortical atrophy, ischemic stroke has been reported as NF1-related causes of seizures.¹⁰ Usually good seizure control on a single or no AED therapy has been reported.¹¹

NF1 vasculopathy is a significant but underrecognized complication of the disease, affecting arterial and venous circulation. The frequency of this vasculopathy is hard to define because screening studies are not routinely done, but the prevalence of vascular lesions in large clinical series is 0.4% to 6.4%. Lin et al.¹² found a 2% prevalence of cardiovascular abnormalities among 2322 participants in the National neurofibromatosis foundation database. aneurysms or stenoses of the aortic, renal, and mesenteric arteries are the most common lesions.¹³ Several retrospective series have noted abnormal cerebral vasculature (eg. Moyamoya disease, intracranial aneurysm) in 2 to 6 percent of children with NF1 who underwent neuroimaging.^{14,15} Most were asymptomatic, but some required surgery for revascularization.

CONCLUSION

In summary, when a child with NF1 presents with seizures, the clinician should exclude not only brain

tumours but also other rarer NF1-related presentations, like hydrocephalus, stroke and vasculopathy. Further study on patients with NF1 and non-structural seizures are desired to determine if NF1 per se might predispose to epilepsy. Careful follow-up and monitoring for signs and symptoms is necessary in case patient does not fulfil the diagnostic criteria initially since a definitive diagnosis usually can be made by the time the child is four years of age. A multidisciplinary team approach is ideal for children with NF1 and seizures, so that the child can be referred to appropriate specialists for a diagnostic workup and treatment. Genetic testing and ante-natal counselling is also recommended for subsequent pregnancies.

ACKNOWLEDGEMENTS

The authors would like to acknowledge the contribution of Dr. Anu Bhandari, professor, department of radiodiagnosis, SMS Medical College & Dr. Varun Verma, Dr. Antricsh Kumar, Dr. Meena Patawat from department of pediatrics.

Funding: No funding sources Conflict of interest: None declared Ethical approval: Not required

REFERENCES

- Evans DG, Howard E, Giblin C, Spencer H, Huson SM, Lalloo F. Birth incidence and prevalence of tumor prone syndromes: estimates from a UK family genetic register service. Am J Med Genet A. 2010;152A:327.
- Stephens K, Kayes L, Riccardi VM, Rising M, Sybert VP, Pagon RA. Preferential mutation of the neurofibromatosis type 1 gene in paternally derived chromosomes. Hum Genet. 1992;88:279.
- Friedman JM, Arbiser J, Epstein JA. Cardiovascular disease in neurofibromatosis 1: report of the NF1 Cardiovascular Task Force. Genet Med. 2002;4:105-11.
- 4. Hsieh HY, Fung HC, Wang CJ, Chin SC, Wu T. Epileptic seizures in neurofibromatosis type 1 are related to intracranial tumors but not to neurofibromatosis bright objects. Seizure. 2011;20: 606-11.
- NIH consensus development program. Neurofibromatosis, national institutes of health consensus development conference statement. Available at: https://consensus.nih.gov/1987/1987 Neurofibramatosis064html.htm. Accessed on 20 June 2020.
- 6. DeBella K, Szudek J, Friedman JM. Use of the national institutes of health criteria for diagnosis of neurofibromatosis 1 in children. Pediatrics. 2000; 105:608.
- 7. Vivarelli R, Grosso S, Calabrese F, Farnetani M, Di Bartolo R, Morgese G, et al. Epilepsy in

neurofibromatosis. Journal of Child Neurology. 2003;18:338-42.

- Serdaroglu E, Konuskan B, Karli Oguz K, Gurler G, Yalnizoglu D, Anlar B. Epilepsy in neurofibromatosis type1: Diffuse cerebral dysfunction?. Epilepsy Behav. 2019;98:6.
- 9. Ostendorf AP, Gutmann DH, Weisenberg JLZ. Epilepsy in individuals with neurofibromatosis type 1. Epilepsia. 2013;54(10):1810-4.
- Santoro C, Bernardo P, Coppola A, Pugliese U, Cirillo M, Giugliano T, et al. Seizures in children with neurofibromatosis type 1: is neurofibromatosis type 1 enough?. Italian Journal of Pediatrics. 2018; 44:41.
- 11. Kulkantrakorn K, Geller TJ. Seizures in neurofibromatosis. Pediatr Neurol. 1998;19:347-50.
- Lin AE, Birch P, Korf BR, Tenconi R, Niimura M, Poyhonen M, et al. Cardiovascular malformations and other cardiovascular abnormalities in neurofibromatosis type I. Am J Med Genet. 2000;95:108-17.

- Oderich G., Sullivan TM, Gloviczki P, Miller DV, Babovic-Vuksanovic D, Macedo TA, et al. Vascular abnormalities in patientswith neurofibromatosis syndrome type I: Clinical spectrum, management, and results. J Vascular Surg. 2007;46(3):475-84.
- 14. Rosser TL, Vezina G, Packer RJ. Cerebrovascular abnormalities in a population of children with neurofibromatosis type 1. Neurology. 2005;64:553.
- 15. Rea D, Brandsema JF, Armstrong D, Parkin PC, DeVeber G, MacGregor D, et al. Cerebral arteriopathy in children with neurofibromatosis type 1. Pediatrics. 2009;124:e476.

Cite this article as: Gopaal N, Sharma JN, Mathur P, Agarwal V, Jadoun L. Neurofibromatosis type-1 with seizures and cerebrovascular malformation: a case study . Int J Contemp Pediatr 2020;7:1933-6.