Case Report

DOI: http://dx.doi.org/10.18203/2320-6012.ijrms20151202

Congenital absence of ribs: a rare association in infant of diabetic mother

Pradipprava Paria*, Sutirtha Roy, Sibnath Gayen, Probodh Ch Mondal, Prativa Biswas, Sibarjun Ghosh

Department of Pediatric Medicine, R G Kar Medical College, Kolkata, West Bengal, India

Received: 08 September 2015 Revised: 10 September 2015 Accepted: 05 October 2015

***Correspondence:** Dr. Pradipprava Paria, E-mail: drpradip83@gmail.com

Copyright: [©] the author(s), publisher and licensee Medip Academy. This is an open-access article distributed under the terms of the Creative Commons Attribution Non-Commercial License, which permits unrestricted non-commercial use, distribution, and reproduction in any medium, provided the original work is properly cited.

ABSTRACT

Maternal diabetes, type1, type 2 or gestational diabetes has an increased risk of congenital malformation in fetus. It is also the most common cause of perinatal mortality in these infants. Although various malformation reported in literature, our case of congenital absence of ribs and adjacent intercostal muscles in an infant of diabetic mother is not reported earlier. Poor glycemic control may be the cause of teratogenesis. Asymptomatic single rib absence is managed conservatively but for absence of multiple ribs, surgical repair is required.

Keywords: Infant of diabetic mother, Congenital absence of ribs, Surgical repair

INTRODUCTION

It is well known that maternal diabetes, type 1 or type 2 including gestational diabetes, increase the risk of congenital malformations.¹ The most frequent types of malformations involve the central nervous. cardiovascular, gastrointestinal, genitourinary, and skeletal systems.² The overall risk is 8-15%, with 30-50% of perinatal fatalities related to major congenital malformations. Poor glycemic control early in pregnancy directly correlates with a higher incidence of congenital malformations.³ While many fetal malformations occur as a result of maternal diabetes, multiple rib abnormality with absence of thoraco-abdominal muscles are not included. We here reported a neonate who was born to mother with type 2 DM, had absence of anterior and anterolateral parts of multiple lower ribs in right side, absence of adjacent intercostal muscles and associated bulging of abdominal viscera, mainly liver.

CASE REPORT

The full term female newborn was product of a nonconsanguineous parent delivered by emergency cesarean section due to fetal distress to a 36 year old second gravid mother. The pregnancy was complicated by type 2 diabetes in mother and she was on insulin injection. Her HbA1C at seven month of gestation was 7.2. HIV and hepatitis B & C serology were negative. Antenatal TORCH screening was also negative. Her thyroid hormone profile was within normal limit. USG abdomen at 24 weeks of pregnancy did not reveal any obvious congenital anomaly or poly/oligo-hydroamnios. The birth weight of the child was 4000 gm, head circumference 35.5 cm, chest circumference 37 cm and length was 50cm. On physical examination, the infant had large, plethoric and moon faced with hairy pinna. Respiratory distress was there with visible central cyanosis. Temperature was 37.2°C, heart rate 134 beats/minute, and respiratory rate 84/ minute. Blood pressure was 76/56 mmHg. Saturation was 70% without oxygen but with 6 lit/min oxygen flow it became 88-94% both in preductal and postductal sites. On systemic examination, there was obvious bulging on right lower thoracic and upper abdominal region, the protruding mass moves with respiration paradoxically. On palpation, the mass is soft, globular and with liver like consistency. Bilateral airentry was there, but a bit diminished in right inframammary, infraaxillary and infrascapular region. On cardiovascular examination, apex was on left 4th intercostal space, just inside the midclavicular line. No other added sound was there over whole of the precordium except s1 & s2. Other systemic examination was within normal limit. Spine was normal, no evidence of any neural tube defect or caudal regression syndrome was there (Figure 1).

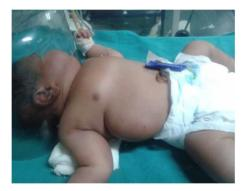

Figure 1: Newborn with respiratory distress and obvious bulging mass in lower thoracic and upper abdominal region of right side.

On investigation, complete blood cell count was: Hb: 21.43 gm%, TC: 12,000/cmm (N_{78} , L_{17} , E_{04} , M_{01} , B_{00}) and platelet count: 1.4 lac/cmm. Serum sodium and potassium were 132 mmol/L and 5.5 mmol/L respectively. Serum urea/creatinin (26/0.78) was also within normal limit. The newborn had maintained her blood sugar throughout the first 48 hours of observation. Portable chest X-ray showed 11 pairs of ribs, deformed 5th rib with wide gap between 5th and 6th, scoliosis in mid thoracic region (Figure 2).

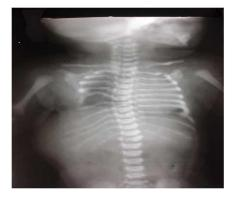

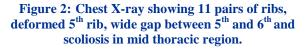

We resuscitated the baby with oxygen, fluid and antibiotic. We had applied adhesive strapping for flail chest. CT scan thorax showed, congenital absence of anterior and anterolateral parts of multiple lower ribs in right side, absence of adjacent intercostal muscles and associated bulging of adjacent abdominal viscera, mainly liver. Bronchial tree was normal (Figure 3 & 4).

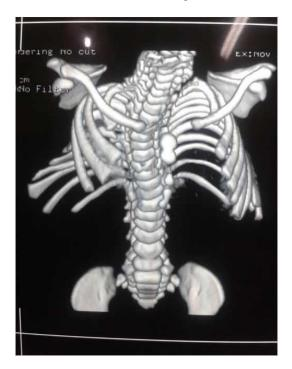

Figure 3: CT scan (3D reconstruction) thorax showed, absence of anterior and anterolateral parts of multiple lower ribs in right side and scoliosis.

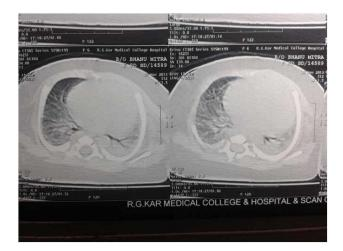

Figure 4: CT scan showed, deficient intercostal muscles in right lower thoracic region and associated bulging of liver through it.

No significant abnormality was in liver, gall bladder, urinary bladder and pelvic organs but left kidney was enlarged without any focal lesion and right kidney was hypoplastic (Figure 5).

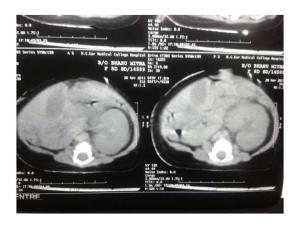

Figure 5: CT abdomen showed, enlarged left kidney and hypoplastic right kidney.

Echocardiography revealed cardiomegaly without any valvular lesion or septal defect. Neurosonography revealed normal brain parenchyma with a normal ventricular system. USG abdomen and pelvis reported normal except abnormal renal findings. Unfortunately, baby died due to septicemia after 10 days of birth.

DISCUSSION

Women with diabetes are at risk for the development of fetal anomalies. The congenital anomaly most specific for IDM is caudal dysplasia (sacral agenesis). Other anomalies involve central nervous system (neural tube defect, holoprosencephaly, anencephaly), genitourinary (hydronephrosis, renal agenesis, double ureter), gastrointestinal (duodenal or anorectal atresia) and congenital heart defect(transposition of great arteries, ventricular septal defect) etc.4,5 There are reports of uncommon anomalies in IDM such as a case with bifid tongue, bronchial arch abnormality, goldenher syndrome, ambiguous genitalia, arthrogryposis multiplex congenita etc. Congenital anomalies in IDM babies correlate with poor metabolic control during the periconception and organogenesis periods and may be due to hyperglycemia induced teratogenesis.⁶ The mechanism by which hyperglycemia disturb embryonic development is controversial, but reduced arachidonic acid and myoinositol levels and accumulation of sorbitol and trace metals in the conceptus have been reported.^{6,7}

Our patient presented with respiratory distress since birth with deficient anterior and anterolateral parts of multiple lower ribs in right side and associated absence of adjacent intercostal muscles. After extensive search we could not find out such a type of presentation of infant of diabetic mother in literature. Ribs develop from cartilaginous costal processes of the developing thoracic vertebrae. Development begins at 9 weeks; secondary ossification centers appear at 15 years.^{8,9} The first seven "true" ribs connect to the sternum via the costal cartilages by day 45. The lower five "false" ribs do not articulate with the sternum. The etiology of rib absence remains unclear. It was postulated that a local blood-supply insufficiency

might result in rib dysplasia during the embryonic period.¹⁰ The absence of parasternal 2nd-5th ribs is common and usually accompanied with dysplasias of mammary glands, subcutaneous tissue and pectoralis muscles. Absence of 6th-12th ribs is rare and usually accompanied with meningomyelocele, diaphragmatic eventration, congenital heart disease etc.¹¹ Short ribs do not extend as far anteriorly as the sternum. As a result volume of the chest is diminished which restricts respiratory motion and causes respiratory insufficiency. Short ribs constitute an integral part of several syndromes. It is more common to see 11 pairs of ribs in the absence of associated anomalies; this situation occurs in 5%-8% of normal individuals.¹²

Usually, asymptomatic single rib absence is managed conservatively. But when several ribs are absent paradoxical breathing may occur i.e., malactic zone is depressed during inspiration and prominent during expiration. Such infants usually manifest dyspnea and cyanosis soon after birth. Emergency operation is necessary in these cases. If the range of rib absence is small, local compression bandaging is used to control paradoxical breathing. However, immediate operation should be performed for infants with repeated infection in the respiratory tract. Options are: for small-range rib absence, adjacent self-rib transplantation, and coverage by the skin flaps by muscles or polyethylene mesh. Large-range rib absence is treated with sternum-reversal operation. The symptoms of untreated patients can be improved with increasing age, but severely deformed spinal column and thorax may be inevitable.¹³

Funding: No funding sources Conflict of interest: None declared Ethical approval: Not required

REFERENCES

- 1. Cordero L, Landon MB. Infant of the diabetic mother. Clin Perinatol. 1993;20:635-48.
- 2. Nold JL, Georgieff MK. Infant of diabetic mothers. Pediatr Clin North Am. 2004;51:619-37.
- 3. Cousins L. Etiology and prevention of congenital anomalies among infants of overt diabetic women. Clin Obstet Gynecol. 1991;34(3):481-93.
- 4. Reece EA, Homko CJ. Infant of diabetic mother. Semin Perinatol. 1994;18(5):459-69.
- 5. Schwartz R, Teramo KA. Effects of diabetic pregnancy on the fetus and newborn. Semin Perinatol. 2000;24(2):120-35.
- Stoll BJ. The endocrine system. In: Behrman RE, Kleigman RM, Jenson HB, Stanton BF, eds. Nelson Textbook of Pediatrics. 18th ed. Philadelphia: Prism Books. WB Saunders; 2007: 783-785.
- 7. Gordon N. Arthrogryposis multiplex congenital. Brain Dev. 1998;20(7):507-11.
- 8. Larsen WJ. The rib. In: Larsen WJ, eds. Essentials of Human Embryology. 2nd ed. New York, NY: Churchill Livingstone; 1998: 47-51.

- 9. Arey LB. The rib. In: Arey LB, eds. Developmental Anatomy: a Textbook and Laboratory Manual of Embryology. 7th ed. Philadelphia, Pa: Saunders; 1974: 409-410.
- Yang QZ, Chen Q, Wang JX. The rib. In: Yang QZ, Chen Q, Wang JX, eds. Congenital Teratology in Infants. Zhengzhou: Publishing Company Affiliated to Henan Medical University; 1999: 59.
- 11. Glass RB, Norton KI, Mitre SA, Kang E. Pediatric ribs: a spectrum of abnormalities. Radiographics. 2002;22:87-104.
- 12. Edwards DK 3rd, Berry CC, Hilton SW. Trisomy 21 in newborn infants: chest radiographic diagnosis. Radiology. 1988;167:317-8.
- 13. Heriot AG, Wells FC. An unusual case of flail chest: surgical repair using Marlex mesh. Thorax. 1997;52:488-9.

Cite this article as: Paria P, Roy S, Gayen S, Mondal PC, Biswas P, Ghosh S. Congenital absence of ribs: a rare association in infant of diabetic mother. Int J Res Med Sci 2015;3:3416-9.