A Morphological And Morphometric Study Of Right Ventricular Papillary Muscles In North Indian Region

Sarangdhar Kumar*, Alok Kumar Singh**, Binod Kumar Tamang***

*Department of Anatomy, Rohilkhand Medical College & Hospitals, Bareilly, Uttar Pradesh, India, **Department of Anatomy, Government Medical College, Jalaun (Orai), Uttar Pradesh, India. ***Department of Anatomy, Sikkim Manipal Institute of Medical Sciences, Gangtok, Sikkim, India.

Abstracts: Background & Objective: Aim of present study was morphological and morphometric observation of papillary muscles of tricuspid valve of human heart. Methodology: This study was carried out in 36 human (24 males and 12 females) heart from adult cadavers, which were dissected according to standard technique. All papillary muscles were observed for their shapes, numbers and dimensions in centimeters. Data were tabulated and statistical comparison were done using "chi square" and "z" test. Results: The average length of anterior, posterior and septal papillary muscle was 1.42 ± 0.29 cm, 0.94 ± 0.23 cm and 0.18 ± 0.08 cm while average breadth of anterior, posterior and septal papillary muscle was 0.41± 0.12 cm, 0.29± 0.09 cm and 0.11± 0.01 cm respectively. The anterior papillary muscles presented 1 head in 27.78% and 2 heads in 25%, while posterior papillary muscles presented with 1 head. Single anterior papillary muscle was found to be 97.22% while posterior papillary muscle was found to be single in 72.28% and double in 27.78. Septal papillary muscle was found to be single in 25% cases and absent in 38.89% cases. Conclusion: Data obtained from this study might be helpful for reparative surgical procedures of tricuspid valve.

[Singh A NJIRM 2015; 6(4):52-55]

Key Words: anterior papillary muscle, tricuspid valve, posterior papillary muscle, septal papillary muscle, morphometry of papillary muscles.

Author for correspondence: Dr. Alok Kumar Singh Department of Anatomy, Government Medical College, Orai (Jalaun), Uttar Pradesh, India, Pin code- 285001. <u>Email:</u> ak30439@gmail.com

eISSN: 0975-9840

Introduction: Papillary muscles are conical projection of the ventricular muscle, the apices which afford the attachment to the chordae tendineae. Papillary muscles play an important role in right ventricular contraction by drawing tricuspid annulus towards the apex. In the right ventricle, three types of papillary muscle are present. These are anterior papillary muscle (APM), posterior papillary muscle (PPM) and septal papillary muscle (SPM). Anterior papillary muscle is largest amongst all, which arises from right antero-lateral ventricular wall. Septal papillary muscle is smallest but typical and arises from the posterior septal limbs of septomarginal trabeculae. Posterior papillary muscle arises from myocardium below the infero-septal commissure and it is frequently bifid or trifid¹. Chordopapillary variations of right ventricles have been reported by Silver et al², Acar et al³ and Wafe et al 4 Papillary muscles and chordae of right ventricle show variations in their number, shape and location⁵. These variations have been correlated with age and race and were classified by Setzer et al⁶. Present study includes a detailed morphological and morphometrical examination of papillary muscles of right ventricles in hearts

from north Indian region in both sex. These findings provide detailed information of anatomical characteristics of papillary muscles of right ventricle, which can be of clinical, racial and surgical importance like in reparative procedures.

Material and Methods: This study was carried out in the Department of Anatomy in SMIMS, Gangtok; Government Medical College, Jalaun (Orai) and RMCH, Bareilly on 36 human hearts from the adult cadavers of known sex which were died of natural cause. The study population consists of 12 hearts from female cadavers and 24 hearts from male cadavers. Each heart was dissected by giving incision near atrioventricular sulcus to the apex of the right ventricle along its right lateral margin, followed by its extension in anterior interventricular groove. After opening, each heart was washed under the tap water to remove the blood clots. morphometric The and morphological parameters of the papillary muscle of the right ventricle evaluated were length, breadth, number and shapes (viz. conical/single headed, flat topped and bifurcated/ double headed) of

pISSN: 2230 - 9969

the anterior, posterior and septal papillary muscle. (Fig.-1, 2, 3) Findings were tabulated followed by statistical comparison between two sexes using 'chi-square' test and 'z' test and important inferences were drawn.

Figure 1: Measurement of Papillary Muscle Using Vernier caliper

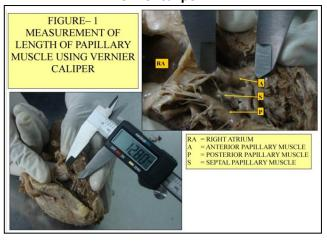

Figure 2: Shapes Of Papillary Muscles- Conical and Flat Topped Papillary Muscles

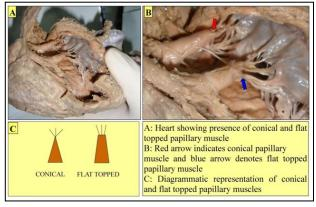

Figure 3: Shapes of Papillary Muscles- Bifurcated Papillary Muscle

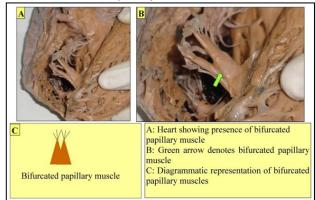

Results: Regarding the morphometry of papillary muscles, significant differences were found

eISSN: 0975-9840

between length of anterior and septal papillary muscles between males and females. (Table-1)

Regarding the shape of papillary muscles, flat topped papillary muscles of right ventricle were commonest amongst anterior and posterior papillary muscles in both sexes. Conical (single headed) papillary muscles of right ventricle were found to be commonest amongst septal papillary muscles in both sexes. (Table-2)

Bifurcated (double headed) papillary muscles were least common type of papillary muscles in right ventricle in males, while conical (single headed) papillary muscles were least common type of papillary muscles in right ventricle in females. (Table-2)

In most of the instances, anterior as well as posterior papillary muscles of right ventricle were single in both sexes. Septal papillary muscles were found to be absent in most of the males, while in case of females, single septal papillary muscles were quite common in right ventricle. (Table-3)

Table 1: Morphometry of papillary muscles and comparison between genders

	Anterior papillary muscle		posterior papillary muscle		Septal papillary muscle	
	Length in cm.	Breadth in cm.	Length in cm.	Breadth in cm.	Length in cm.	Breadth in cm.
Males	1.54 ±	0.42 ±	0.97 ±	0.30 ±	0.21 ±	0.11 ±
mean ± SD)	0.27	0.11	0.25	0.09	0.1	0.01
Range	1.10 -	0.20 -	0.60 -	0.20 -	0.15 -	0.1 -
	2.00	0.60	1.50	0.60	0.30	0.13
Females	1.17 ±	0.35 ±	0.88 ±	0.26 ±	0.15 ±	0.11 ±
mean ± SD)	0.13	0.14	0.17	0.08	0.032	0.013
Range	0.90 -	0.20 -	0.60 -	0.20 -	0.10 -	0.1 -
	1.30	0.60	1.20	0.40	0.20	0.13
Statistical	Z = 5.55	Z = 1.514	Z= 1.271	Z= 1.355	Z= 1.961	Z= 0
result	S	NS	NS	NS	S	NS

(S = Significant, NS= Not significant)

Table 2: Distribution of shape in three muscle groups

8.0463								
	Anterior		Posterior		Septal			
Chanas	papillary		papillary		papillary			
Shapes	muscle		muscle		muscle [#]			
	М	F	М	F	М	F		
Conical/								
single	8	2	8	2	12	10		
headed								
Flat	10	7	10	7	0	0		
topped	10	'	10	,	U	U		
Bifurcated/								
double	6	3	6	3	0	0		
headed								
	$X^2=1.26$		$X^2 = 1.26$		$X^{2}=0$			
	p>0.05		p>0.05		p>0.05			
	NS		NS		NS			

(*Septal papillary muscle was absent in 14 hearts, M = Male, F = Female, NS= Not significant)

Table 3: Number of papillary muscles

Number	Anterior		Posterior		Septal		
	papillary		papillary		papillary		
	muscle		muscle		muscle		
	М	F	Μ	F	Μ	F	
	(n =24)	(n =12)	(n =24)	(n =12)	(n =24)	(n =12)	
0	0	0	0	0	12*	2*	
1	23	12	19	7	2	7	
2	0	0	5	5	2	2	
3	1	0	0	0	7	1	
4	0	0	0	0	1	0	
5	0	0	0	0	0	0	
	$X^2 = 0.50$		$X^2 = 0.51$		$X^2 = 12.85$		
	p>0.05		p>0.05		p<0.01		
	NS		NS		Significant		

(* = absent, NS= not significant, n= number of specimen, M = Male, F = Female)

Discussion: The average length of anterior papillary muscle was found to be 1.42± 0.29 cm, ranging from 0.9 cm to 2.0 cm (**Table-1**). Harsha BR et al⁷noted average length of anterior papillary muscle was 1.49± 0.4 cm, ranging from 0.6 cm to 2.9 cm. The average breadth of anterior papillary muscle was 0.41± 0.12 cm, ranging from 0.2 cm to 0.6 cm (**Table-1**). Harsha BR et al⁷ noted average breadth of anterior papillary muscle was 1.05± 0.4 cm, ranging from 0.3 cm to 1.4 cm. Average length and breadth of anterior papillary muscle was found to be 1.9 cm and 1.1 cm respectively by Nigri et al⁵.

The average length of posterior papillary muscle was found to be 0.94± 0.23 cm, ranging from 0.6 cm to 1.5 cm (**Table-1**). Average length of posterior papillary muscle was found to be 1.15 cm by Nigri et al⁵. The average breadth of posterior papillary muscle was 0.29± 0.09 cm, ranging from 0.2 cm to 0.6 cm (**Table-1**).

The average length of septal papillary muscle was found to be 0.18± 0.08 cm, ranging from 0.1 cm to 0.3 cm (Table-1). Harsha BR et al⁸ noted average length of septal papillary muscle was 0.7± 0.2 cm, ranging from 0.3 cm to 1.3 cm. The average breadth of septal papillary muscle was 0.11± 0.01 cm, ranging from 0.1 cm to 0.13 cm (Table-1). Harsha BR et al⁸ noted average breadth of septal papillary muscle was 0.5± 0.2 cm, ranging from 0.2 cm to 0.8 cm. Average length of septal papillary muscle was found to be 0.6 cm by Nigri et al⁵.

In the present study anterior and posterior papillary muscles were present in all the cases (**Table-2, 3**) similar to the finding of Nigri et al⁵. Anterior papillary muscles were found to be present in all cases in the study of Wafae et al⁴, Harsha BR et al⁷, Priya P et al⁹, Gerola et al¹⁰ and Motabagani MAB et al¹¹, while Begum et al¹²found that anterior papillary muscles were absent in 8% cases.

Septal papillary muscles were found to be absent in 38.8% cases (33.3% males, 5.5% females). (Table-2, 3) In the study of Nigri et al⁵, they found that septal papillary muscles were absent in 21.5% cases, while Begum et al¹²found that septal papillary muscles were absent in 24% cases. Harsha BR et al⁸ found that 4.2% heart showed absence of septal papillary muscles. Septal papillary muscles were found to be present in all cases in the study of Wafae et al⁴, Gerola et al¹⁰ and MotabaganiMAB et al¹¹.

The anterior papillary muscles presented 1 head (conical shape) in 27.78% and 2 heads (bifurcated shape) in 25% (Table-2), while Nigri et al⁵found 1 head in 81% and 2 heads in 19% of anterior papillary muscles. The posterior papillary muscles presented 1 head (conical shape) in 27.78% and 2 heads (bifurcated shape)

pISSN: 2230 - 9969

eISSN: 0975-9840

54

in 25% **(Table-2)**, while Nigri et al⁵found 1 head in 25.4% and 2 heads in 46.8% of posterior papillary muscles. In this study there was no anterior or posterior papillary muscle which showed ≥3 heads **(Table-2)**. Nigri et al⁵even found 3 heads in 21.5% and 4 heads in 6.3% of posterior papillary muscles.

All the septal papillary muscles presented with 1 head **(Table-2)**, while Nigri et al⁵found 1 head in 41.7%, 2 heads in 16.5%, 3 head in 12.7% and 4 head in 7.6% of septal papillary muscles.

In the present study, single anterior papillary muscle was found to be 97.22% (Table-3), while Begum et al¹² found single anterior papillary muscle in 92% cases in right ventricle. The posterior papillary muscle was found to be single in 72.28% and double in 27.78% (Table-3), while in study of Begum et al¹²posterior papillary muscle was single in 28% and double in 32% cases. Septal papillary muscle was found to be single in 25% cases and absent in 38.89% cases (Table-3), while in study of Begum et al¹² septal papillary muscle was single in 46% cases and absent in 30% cases.

Conclusion: These findings provide detailed information of anatomical characteristics of papillary muscles of right ventricle from North Indian region and compares the same with the data of different global regions, which can be of clinical, racial and surgical importance like in reparative procedures.

References:

- Standring S, Borley NR, Collins P, Crossman AR, Gatzoulis MA, Healy JC et al. Gray's Anatomy: The Anatomical Basis of Clinical Practice. 40th ed. Philadelphia: Churchill Livingstone Elsevier 2008: 966-7
- Silver MD, Lam JHC, Rangnathan N, Wigle ED. Morphology of human tricuspid valve: tendinous cords: a new classification. Circulation 1971; 43:333-348
- Acar C, Perier P, Fotaliran F, Dloche A, Carpentier A. Anatomical study of the tricuspid valve and its variations. Surgical and Radiologic Anatomy1990;12 (Pt 3):229-30

- 4. WafaeN, Hayashi H, Gerola L R, Vleira MC. Anatomical study of tricuspid valve. Surgical and Radiologic Anatomy 1990;12 (Pt 1):37-41
- Nigri GR, DiDlo LJA, Baptista CAC. Papillary muscles and tendinous cords of the right ventricle of the human heart: morphological characteristics. SurgRadiolAnat 2001;23 (Pt 1):45-49
- Setzer E, Ermocilla R, Tonkin I, John E, Sansa M, Cassady G. Papillary muscle necrosis in a neonatal autopsy population: incidence and associated clinical manifestations. J Pediatr 1980; 96:289-294
- 7. Harsha BR, Dakshayani KR. Morphometric Study on Anterior Papillary Muscles of Human Tricuspid Valve. International Journal of Recent Trends in Science and Technology2014;10 (Pt1):108-110
- 8. Harsha BR, Dakshayani KR. Morphometric Study on Septal Papillary Muscles of Human Tricuspid Valve. Global Journal of Medical research: I Surgeries and Cardiovascular System 2014,14 (Pt1)
- Parvatha P, Hannah SR, Aruna S, Balaji KVV Study on variations in the anterior papillary muscle of the right ventricle. International journal of innovative research & development2014;3 (Pt 3):16-19
- Gerola LR, Wafae. N, Vieira MC, Juliano Y, Smith R, Prates JC. Anatomic study of the Tricuspid valve in children. Surgical and Radiologic Anatomy 1990; 23 (Pt 3):149-53
- 11. Motabagani MAB. Comparative, morphometric and histological studies of the Tricuspid valve complex in human and some mammalian hearts. J AnatSoc India 2006; 55 (Pt1):1-23
- 12. Begum JA, Khalil M, Rehman H, Adiluzzaman AA. A morphological and morphometric study of the right ventricular papillary muscle of autopsied heart of Bangladeshi people. Mymensingh J.2006;15 (Pt 2):131-134.

Conflict of interest: None

Funding: None

eISSN: 0975-9840

Cite this Article as: Shashikumar B M, Sheethal M P, Knowledge, Attitude And Practices Regarding AYUSH Among The Allopathic Doctors In Mandya District Natl J Integr Res Med 2015; 6(4):52-55

pISSN: 2230 - 9969